

BASAL CELL ADENOMA OF THE SUPERFICIAL PAROTID GLAND – A RARE CASE REPORT**Dr. Yengkhom Daniel Singh*¹ and Dr. Hemalatha Ganapathy²**¹Post Graduate, Department of Pathology, Sree Balaji Medical College and Hospital, Chennai.²HOD & Professor, Department of Pathology, Sree Balaji Medical College and Hospital, Chennai.***Corresponding Author: Dr. Yengkhom Daniel Singh**

Post Graduate, Department of Pathology, Sree Balaji Medical College and Hospital, Chennai.

Article Received on 27/12/2018

Article Revised on 17/01/2019

Article Accepted on 07/02/2019

ABSTRACT

The term 'monomorphic' adenoma was used for all benign salivary gland tumours except for pleomorphic adenoma.^[1] Basal cell adenoma (BCA) is a rare form of benign salivary gland neoplasm comprising small basaloid cells and ductal epithelial cells as nests and cords.^[2] It is commonly seen in women above their 4th/5th decade and accounts for 1-3.7% of all salivary gland tumours.^[2,3] The prognosis of BCA is comparatively very good to its counterpart 'basal cell adenocarcinoma' therefore, is of utmost importance in differentiating the two.^[2] We discuss a rare case of basal cell adenoma of the superficial parotid gland.

KEYWORDS: Monomorphic, Pleomorphic, Basaloid, Adenoma, adenocarcinoma.**INTRODUCTION**

Basal cell adenoma is a rare form of benign salivary gland neoplasm comprising small basaloid cells and ductal epithelial cells as nests and cords.^[2] It occurs most commonly in the parotid gland but rare occurrences in periparotid lymph nodes and other minor salivary glands have also been noted.^[4]

Macroscopically, they are encapsulated, homogenous and often cystic with well circumscribed margin with light tan to brown cut surfaces.^[5] The membranous variety, often tend to be multifocal and multinodular.^[5]

Surgical excision is the treatment of choice for BCA.^[5] Recurrence is very rare except for the membranous type of BCA with recurrence rate of 25%, owing to its multifocal nature.^[6]

BCA rarely undergo malignant transformation (4%) to basal cell adenocarcinoma, adenoid cystic carcinoma, salivary duct carcinoma or adenocarcinoma NOS (not otherwise specified).^[7,8] Transformation rate also is higher in membranous variety of BCA (28%).^[6]

CASE REPORT

Case: A 40 years old women came to the Surgery OPD with complaints of a swelling over the right side of the neck, just below the ear for the past 8 years.

On examining, a swelling was present in the right parotid region, measuring 2 x 2 cm approximately. The swelling was firm in consistency, non-tender and immobile.

Fnac of the swelling was done and was interpreted as Monomorphic adenoma. Smears showed numerous uniform basaloid cells with round to oval nuclei and scanty cytoplasm. The cells form irregular nests and trabeculae with occasional tubular or peripheral palisading structures. Background stroma shows intermixing with the epithelial cells.

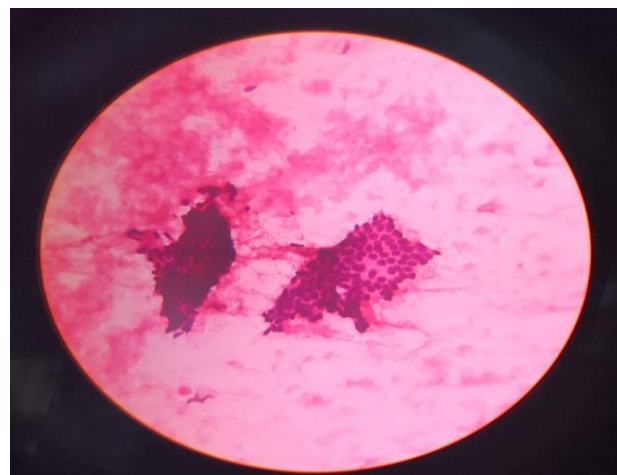

Figure 1: FNAC of the parotid swelling; May-Grünwald Giemsa (MGG) stain.

Basaloid cells with round to oval nuclei and scanty cytoplasm arranged in irregular nests and trabeculae

Histopathology

We received multiple grey white soft tissue fragments. The largest fragment measured 2.5 x 1.5 x 1 cm; smallest fragment measured 0.5 cm in diameter. Cut surface of largest fragment was grey white in colour with focal cartilagenous tissue which was firm. Cut surface of the smallest fragment was also grey white and firm. Three random bits were taken and embedded. Remaining tissue was left for storage.

Examination: Sections showed tumour composed of bi-layered strands of columnar cells in a loose and well vascularised stroma. The tumour cells were arranged in tubules, nests and trabecular pattern with **peripheral palisading**, resembling basaloid appearance. There is deposition of eosinophilic material within the tubules. No evidence of atypia was noted.



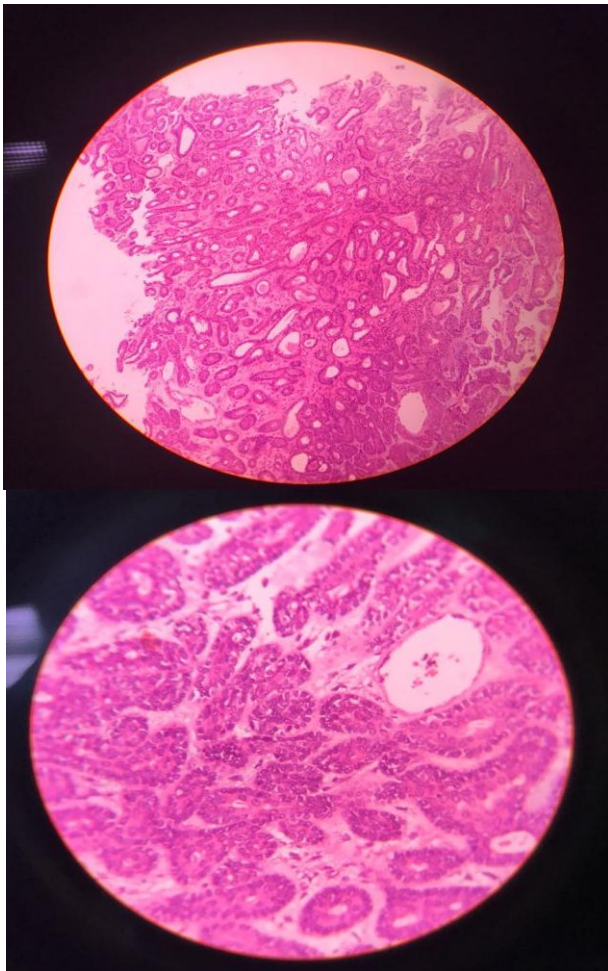

Figures 2: (10x), 3,4(40x): H&E. Tumour cells with bi-layered strands of columnar cells in a loose and well vascularised stroma arranged in tubules, nests and trabecular pattern with peripheral palisading.



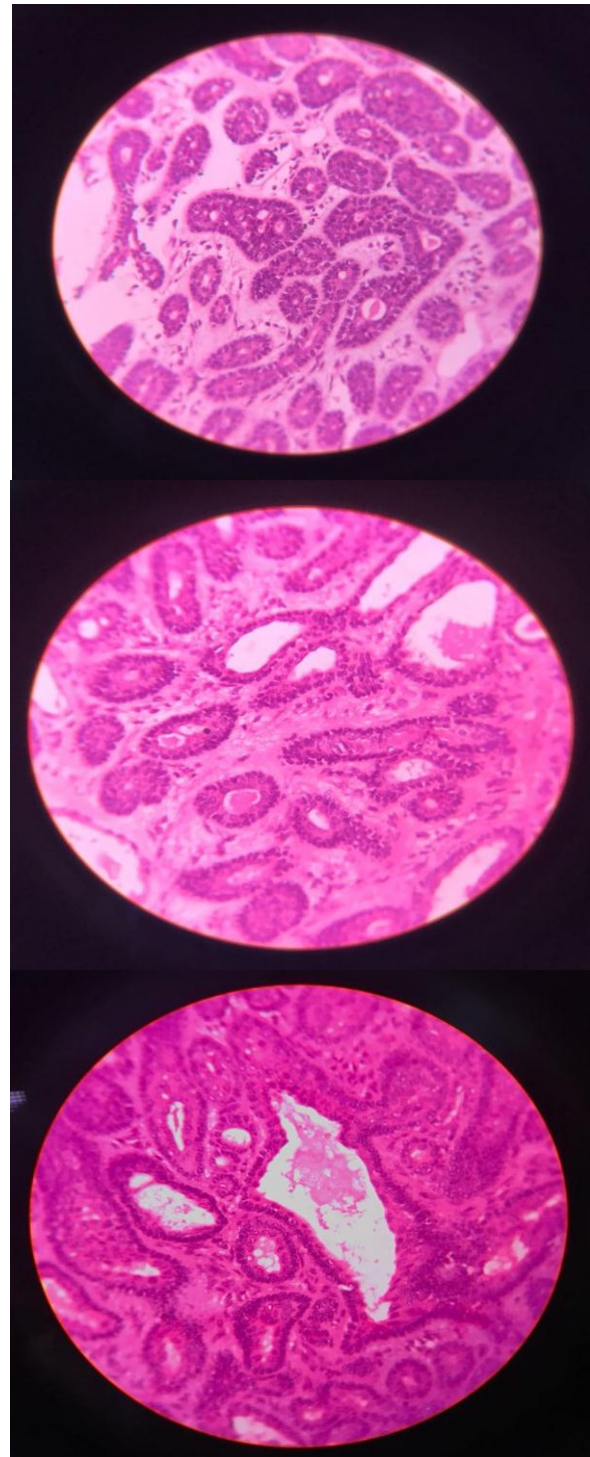

Figures 5,6: (40x): H&E. Cystic degeneration and deposition of eosinophilic material within the tubules.

Impression: Basal Cell Adenoma.

DISCUSSION

The diagnosis of BCA is made by Histological examination supported by cytological findings as well as clinical profile of the patient.

Immunohistochemistry i) Epithelial markers (demonstrated in luminal cells) - low molecular weight

cytokeratin, CEA, EMA.^[5] ii) Myoepithelial markers (demonstrated in peripheral basaloid cells) – p63, calponin, actin, GFAP, S100.^[9,10,11]

iii) Nuclear expression of β -catenin (CTNNB1 gene).^[12] BCA has an excellent prognosis with a very low recurrence rate; sparing the membranous type, which has a recurrence rate of approximately 25%.^[6] Transformation of BCA to basal cell carcinoma rarely occurs, but has a higher tendency in the membranous type (28%).^[7,8]

BCA has 4 histological patterns: 1) Solid pattern, characterized by sheets of basaloid cells separated by collagenous stroma. 2) Tubular pattern, characterized by glandular formations. 3) Trabecular pattern, characterized by nests and cords of basaloid cells separated by cellular stroma. 4) Membranous pattern, characterized by thick bands of hyaline material at the periphery of basaloid cells.^[13,14,15,16,17]

The membranous variant can be distinguished by PAS-positivity of the hyaline basal lamina.^[5] Focal metaplasia can also occur.^[5] It should be distinguished clinically from a malignant tumour due to its multinodularity and salivary gland entrapment.^[5]

Membranous basal cell adenoma should be microscopically distinguished from dermal cylindroma.^[18,19] An entity, Brooke-Spiegler syndrome (familial cylindromatosis or turban turner syndrome) caused by germline mutation of CYLD gene at chromosome 16q12-q13 is frequently synchronous with membranous basal cell adenoma; giving the later the name 'dermal analogue tumour'.^[20,21]

Cribriform variant of BCA, may sometimes be mistaken for adenoid cystic carcinoma due to its cribriform appearance.^[1,5] They are encapsulated and present as cystically dilated spaces (pseudocysts) grouped together as expanded jigsaw puzzle-like lobules which merge with the basaloid lobules of BCA.^[22] Focally S100+ spindle cells are present in the stroma.^[5]

Pleomorphic adenoma is distinguished from BCA by the typical presence of fibrillary chondromyxoid ground substance with variable cellularity and poorly cohesive clusters & sheets.^[23,24] Myoepithelial cells are mainly spindle shaped with regular ovoid nuclei.^[23,24]

Basal cell adenocarcinoma is the malignant counterpart of BCA and presents with similar architecture and immunohistochemistry profile.^[25,26,27,28] They differ from BCA in their infiltrative quality, perineurial spread, vascular invasion, cytologic atypia and mitotic activity.^[1]

IHC profiling of p53, BCL2, EGFR expressions can also be done.^[29]

CONCLUSION

This was a rare case of basal cell adenoma in the superficial parotid gland. The clinical, cytological and histological features are relevant in diagnosing and classifying BCA into its patterns. The common confusing differential diagnosis and histomorphology have been reviewed. Newer techniques like IHC may also help in diagnosing BCA and differentiate from other salivary gland tumours.

ACKNOWLEDGEMENT: None.

CONFLICT OF INTEREST: The authors declare that they have no conflict of interest.

REFERENCES

1. Mchugh, Jonathan b. "Major and Minor Salivary Glands." *Rosai and Ackerman's Surgical Pathology*, by Juan Rosai and Lauren V. Ackerman, Mosby Elsevier, 2011; 245–246.
2. Gnepp D.R., Nagao T. "Tumours of Salivary Glands." *WHO Classification of Head and Neck Tumours*, by Adel K. El-Naggar et al., World Health Organization, 2017; 187–188.
3. Batsakis JG, Brannon RB, Sciubba JJ. Monomorphic adenomas of major salivary glands: a histologic study of 96 tumours. *Clinical Otolaryngology & Allied Sciences*, 1981 Apr; 6(2): 129-43.
4. Luna MA, Eugenia Tortoledo M, Allen M. Salivary dermal analogue tumors arising in lymph nodes. *Cancer*, 1987 Mar 15; 59(6): 1165-9.
5. Wah cheuk, John k.c. chan. "Tumours of the Salivary Glands." *Diagnostic Histopathology of Tumors*, by Christopher D. M. Fletcher, Elsevier Saunders, 2013; 288–292.
6. Luna MA, Batsakis JG, El-Naggar AK. Basaloid monomorphic adenomas. *Annals of Otolaryngology, Rhinology & Laryngology*, 1991 Aug; 100(8): 687-90.
7. Nagao T, Sugano I, Ishida Y, Matsuzaki O, Konno A, Kondo Y, Nagao K. Carcinoma in basal cell adenoma of the parotid gland. *Pathology, research and practice*, 1997; 193(3): 171-8.
8. Gallimore AP, Spraggs PD, Allen JP, Hobsley M. Basaloid carcinomas of salivary glands. *Histopathology*, 1994 Feb; 24(2): 139-44.
9. Bilal H, Handra-Luca A, Bertrand JC, Fouret PJ. P63 is expressed in basal and myoepithelial cells of human normal and tumor salivary gland tissues. *Journal of Histochemistry & Cytochemistry*, 2003 Feb; 51(2): 133-9.
10. Edwards PC, Bhuiya T, Kelsch RD. Assessment of p63 expression in the salivary gland neoplasms adenoid cystic carcinoma, polymorphous low-grade adenocarcinoma, and basal cell and canalicular adenomas. *Oral Surgery, Oral Medicine, Oral Pathology, Oral Radiology, and Endodontology*, 2004 May 1; 97(5): 613-9.

11. Weber A, Langhanki L, Schütz A, Gerstner A, Bootz F, Wittekind C, Tannapfel A. Expression profiles of p53, p63, and p73 in benign salivary gland tumors. *Virchows Archiv*, 2002 Nov 1; 441(5): 428-36.
12. Kawahara A, Harada H, Abe H, Yamaguchi T, Taira T, Nakashima K, Mihashi H, Akiba J, Kage M. Nuclear β -catenin expression in basal cell adenomas of salivary gland. *Journal of Oral Pathology & Medicine*, 2011 Jul; 40(6): 460-6.
13. Stanley MW, Horwitz CA, Rollins SD, Powers CN, Bardales RH, Korourain S, Stern SJ. Basal cell (monomorphic) and minimally pleomorphic adenomas of the salivary glands: Distinction from the solid (anaplastic) type of adenoid cystic carcinoma in fine-needle aspiration. *American journal of clinical pathology*, 1996 Jul 1; 106(1): 35-41.
14. Klijanienko J, El-Naggar AK, Vielh P. Comparative cytologic and histologic study of fifteen salivary basal-cell tumors: Differential diagnostic considerations. *Diagnostic cytopathology*, 1999 Jul; 21(1): 30-4.
15. Gardner DG, Daley TD. The use of the terms monomorphic adenoma, basal cell adenoma, and canalicular adenoma as applied to salivary gland tumors. *Oral Surgery, Oral Medicine, Oral Pathology*, 1983 Dec 1; 56(6): 608-15.
16. Crumpler C, Scharfenberg JC, Reed RJ. Monomorphic adenomas of salivary glands. Trabecular-tubular, canalicular, and basaloid variants. *Cancer*, 1976 Jul; 38(1): 193-200.
17. Dardick I, Lytwyn A, Bourne AJ, Byard RW. Trabecular and solid-cribriform types of basal cell adenoma: A morphologic study of two cases of an unusual variant of monomorphic adenoma. *Oral surgery, oral medicine, oral pathology*, 1992 Jan 1; 73(1): 75-83.
18. Batsakis JG. Basal cell adenoma of the parotid gland. *Cancer*, 1972 Jan; 29(1): 226-30.
19. Batsakis JG, Brannon RB. Dermal analogue tumours of major salivary glands. *The Journal of Laryngology & Otology*, 1981 Feb; 95(2): 155-64.
20. Biggs PJ, Wooster R, Ford D, Chapman P, Mangion J, Quirk Y, Easton DF, Burn J, Stratton MR. Familial cylindromatosis (turban tumour syndrome) gene localised to chromosome 16q12-q13: evidence for its role as a tumour suppressor gene. *Nature genetics*, 1995 Dec; 11(4): 441.
21. Choi HR, Batsakis JG, Callender DL, Prieto VG, Luna MA, El-Naggar AK. Molecular analysis of chromosome 16q regions in dermal analogue tumors of salivary glands: a genetic link to dermal cylindroma?. *The American journal of surgical pathology*, 2002 Jun 1; 26(6): 778-83.
22. Tian Z, Hu Y, Wang L, Li L, Zhang C, Li J. An unusual cribriform variant of salivary basal cell tumours: a clinicopathological study of 22 cases. *Histopathology*, 2012 Nov; 61(5): 921-9.
23. Wah cheuk, John k.c. chan. "Tumours of the Salivary Glands." *Diagnostic Histopathology of Tumors*, by Christopher D. M. Fletcher, Elsevier Saunders, 2013; 277-84.
24. Mchugh, Jonathan b. "Major and Minor Salivary Glands." *Rosai and Ackerman's Surgical Pathology*, by Juan Rosai and Lauren V. Ackerman, Mosby Elsevier, 2011; 240-42.
25. Ellis GL, Wiscovitch JG. Basal cell adenocarcinomas of the major salivary glands. *Oral Surgery, Oral Medicine, Oral Pathology and Oral Radiology*, 1990 Apr 1; 69(4): 461-9.
26. Gallimore AP, Spraggs PD, Allen JP, Hobsley M. Basaloid carcinomas of salivary glands. *Histopathology*, 1994 Feb; 24(2): 139-44.
27. Muller S, Barnes L. Basal cell adenocarcinoma of the salivary glands: report of seven cases and review of the literature. *Cancer: Interdisciplinary International Journal of the American Cancer Society*, 1996 Dec 15; 78(12): 2471-7.
28. Williams SB, Ellis GL, Auclair PL. Immunohistochemical analysis of basal cell adenocarcinoma. *Oral surgery, oral medicine, oral pathology*, 1993 Jan 1; 75(1): 64-9.
29. Nagao T, Sugano I, Ishida Y, Hasegawa M, Matsuzaki O, Konno A, Kondo Y, Nagao K. Basal cell adenocarcinoma of the salivary glands: comparison with basal cell adenoma through assessment of cell proliferation, apoptosis, and expression of p53 and bcl-2. *Cancer: Interdisciplinary International Journal of the American Cancer Society*, 1998 Feb 1; 82(3): 439-47.